

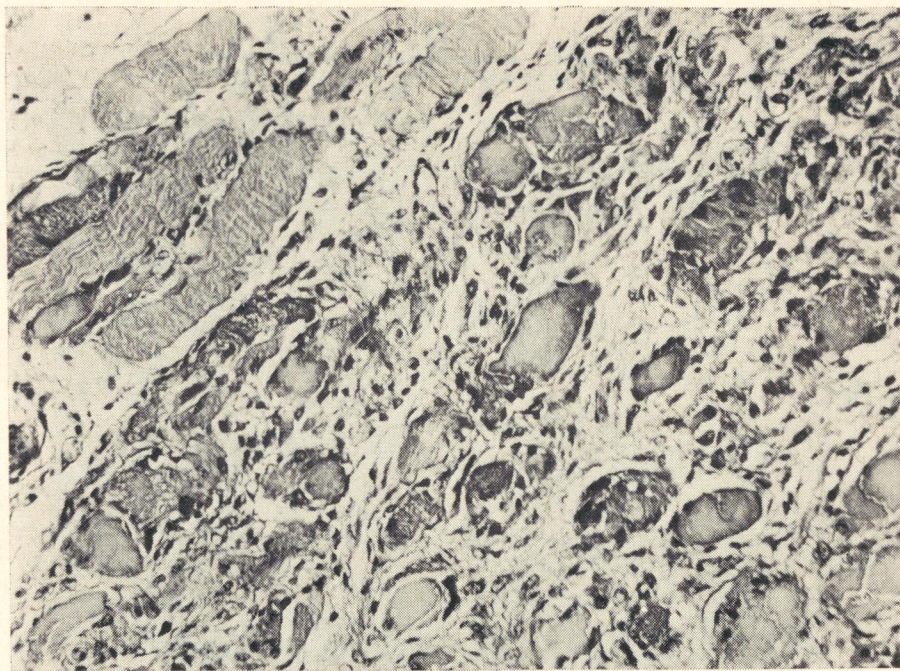


Fig. 2.

Myolysis and postnecrotic fibrosis of the skeletal muscles of a ABD2F₁-mouse receiving a single oral dose of 400 mg/kg tilorone · HCl. × 190, HE.